FOCUS SESSION



# Imaging findings in congenital Zika virus infection syndrome: an update

Andrea Silveira de Souza<sup>1</sup> · Patrícia Soares de Oliveira-Szjenfeld<sup>2,3</sup> · Adriana Suely de Oliveira Melo<sup>4,5</sup> · Luis Alberto Moreira de Souza<sup>1</sup> · Alba Gean Medeiros Batista<sup>4,6</sup> · Fernanda Tovar-Moll<sup>1,7</sup>

Received: 9 October 2017 / Accepted: 17 October 2017 © Springer-Verlag GmbH Germany 2017

#### Abstract

*Background* Zika virus (ZIKV) is a neurotropic and neurotoxic RNA Flavivirus prompt to cause severe fetal brain dysmorphisms during pregnancy, a period of rapid and critical central nervous system development. A wide range of clinicoradiological findings of congenital ZIKV infections were reported in the literature, such as microcephaly, overlapping sutures, cortical migrational and corpus callosum abnormalities, intracranial calcifications, ventriculomegaly, brain stem and cerebellar malformations, spinal cord involvement, and joint contractures. ZIKV is also related to other severe neurological manifestations in grown-up individuals such as Guillain-Barré syndrome and encephalomyelitis.

*Purpose* Our purpose is to review the radiological central nervous system abnormalities of congenital ZIKV infection syndrome on different imaging modalities.

**Keywords** Zika · ZIKV · Microcephaly · Congenital malformation · Brain calcifications · Ventriculomegaly · Arthrogryposis

Fernanda Tovar-Moll fernanda.tovarmoll@idor.org

- <sup>1</sup> D'Or Institute for Research and Education (IDOR), Rua Diniz Cordeiro, 30, Botafogo, Rio de Janeiro 22281-100, Brazil
- <sup>2</sup> Department of Diagnostic Imaging, Federal University of São Paulo, São Paulo, Brazil
- <sup>3</sup> Foundation Institute for Education and Research in Diagnostic Imaging (FIDI), Federal University of São Paulo, São Paulo, Brazil
- <sup>4</sup> Research Institute Professor Amorim Neto (IPESQ), Campina Grande, PB, Brazil
- <sup>5</sup> UNIFACISA, Campina Grande, PB, Brazil
- <sup>6</sup> Hospital Pedro I, Campina Grande, PB, Brazil
- <sup>7</sup> Federal University of Rio de Janeiro (UFRJ), Rio de Janeiro, Brazil

# Introduction

Zika virus has shown striking capacity to knock out neurogenesis [1-3] and increase neuronal apoptosis over progenitor cells [3-5] or even on differentiated cells [6]. This neurotropic and neurotoxic RNA Flavivirus virus can be transmitted through the bite of infected female mosquito vectors [4, 7-11], sexually [2, 11], or by vertical transmission as the virus is able to cross the fetal-placental barrier [7, 12-15].

Different studies detected Zika virus (ZIKV) infection in fetal cerebral tissue [6, 12, 13, 16–20], in cerebral spinal fluid [13, 17, 20, 21] and meninges [7, 17] of microcephalic newborns, in umbilical cord [19], and in the amniotic fluid [6, 7, 13, 14, 16, 18, 20] and placenta [1, 7, 13, 15, 20] of pregnant mothers. Suspicion of maternal ZIKV infection should be raised in women who experience low-grade fever, arthralgia, headache, conjunctivitis, myalgia, and a characteristic rash during pregnancy [1, 9–11, 19].

Adverse pregnancy outcomes due to maternal ZIKV infection seem to be related to the gestational time of infection [17], presenting a potential peak risk during 14 to 17 gestational weeks. According to Johansson [22], the risk of adverse events may be higher in symptomatic infections. Nevertheless, mild and undetected infections also contribute substantially to a great number of fetal infections [1, 22].

In this paper, we will review the imaging findings of congenital ZIKV infection syndrome (CZS) and comment some possible explanations for the most common abnormalities.

#### **Imaging instruments and findings**

Imaging techniques are essential tools for the in vivo detection of major abnormalities related to CZS, with prognostic importance. Here, the most relevant features of each radiological technique are addressed, followed by an update on CZS imaging findings.

#### Ultrasonography

Ultrasonography is a low-cost noninvasive technique that lacks the use of ionizing radiation and is ideal for monitoring fetal anatomy, biometrical indices, amniotic fluid levels, and placental health [7, 20, 23]. Other related methods are ultrasound-guided transabdominal amniocentesis to investigate causes of congenital fetal damage [13, 18, 20, 23]; transfontanellar ultrasonography [40]; and Doppler scans to evaluate major arteries and veins [7, 13, 20, 24], fetal growth restriction, and oligohydramnios [45].

When fetal cranial circumference (CC) is below two standard deviations (SD) from the expected mean value for gestational age, with or without other central nervous system (CNS) anomalies, fetal ZIKV infection should be considered or ruled out [25]. When CC is below three SD, newborns are considered to have severe microcephaly [1, 25].

# **Computed tomography**

Computed tomography (CT) scan uses ionizing radiation and allows multiplanar reformations (MPR) and 3D reconstructions, which are especially useful as a screening method for cranial and skeletal anomalies. CT requires immobility, so sedation may be necessary, especially in older infants [26].

#### Fetal and postnatal magnetic resonance

It is an expensive imaging technique with more restrained availability in the public health system, with, however, an enormous advantage regarding the high quality and detailed images that can be obtained [7, 23, 25].

# **Imaging findings**

The most striking findings are intrauterine fetal growth retardation [6, 14, 16, 23], cerebral atrophy (small brain) with microcephaly (small head, with craniofacial disproportion) [4, 7–10, 12, 13, 16, 17, 20, 27], ventriculomegaly (usually asymmetrical) [7, 13, 17, 20, 26, 28, 29], and brain calcifications (particularly in the gray-white matter junction, the basal ganglia, and/or the thalamus) [7–9, 12, 16, 17, 23, 27–29] (Fig. 1).

Nevertheless, CZS has a wide range of other clinicalradiological findings such as skull collapse with overlapped sutures with redundant scalp skin, prominent occipital bone [7, 23, 26, 30, 31], cortical and white matter volume loss, callosal abnormalities, defective neuronal migration (agyria, pachygyria, polymicrogyria), cerebellar hypoplasia or maldevelopment, ventriculomegaly [7, 13, 20, 26, 30], intraventricular septations [7, 13, 26, 30], subependymal cysts [13, 23], brain stem abnormalities [7, 13, 20, 23], thalamus absence [7], degeneration of the long descending tracts in the brain stem and spinal cord [12, 17, 32], and arthrogryposis [7, 8, 20, 26, 27, 30]. Although amniotic fluid volume may be completely normal during pregnancy [20], there are reports of both polyhydramnios and oligohydramnios [7, 18, 19, 33]. Single umbilical artery [19] and fetal hydrops [1] have also been addressed.

#### Supratentorial brain anomalies

#### Microcephaly

Microcephaly is the most recognized manifestation of CZS [1, 25, 30], accompanied by craniofacial disproportion and decreased vertical size of the skull [26, 30, 31]. This finding is commonly associated with redundant skin [26, 30] that may be particularly evident in the forehead or in the occipital and nuchal regions [20, 30]. Craniofacial abnormalities have also been described, such as hypertelorism, flat midface, low nasal bridge, and short nose [1].

Small birth head size for gestational age indicates possible brain growth impairment [1, 20, 27, 31, 34], which is an import risk factor for motor and cognitive development. Microcephaly may be due to viral effects on neuronal formation during embryogenesis, but can also take place as a part of fetal brain disruption sequence (FBDS) [20, 30, 31, 34, 35] even in the late stages of the third trimester wherein fetal brain tissue destruction occurs secondary to different forms of vascular injury with interruption of blood supply to the central nervous system [29, 35]. FBDS is described as a rare cause of extreme microcephaly with normal brain growth throughout the first 18 weeks of gestation. Brain destruction and volume loss leads to diminished intracranial pressure with fetal skull collapse and consequent overlapping sutures, scalp rugae with normal hair patterning, redundant and folded skin, and marked neurological impairment [10, 27, 30, 31, 35] (Fig. 2).

Del Campo et al. [30] describe skull collapse with normal hair patterning in most microcephalic CZS children evaluated in their study (fetus usually later than 16 weeks). It is interesting to notice that hair scalp patterns depend on underlying brain growth from 10 to 16 gestational weeks. They also observed some severe microcephalic cases with abnormal hair patterns, suggesting that the onset of events leading to these dysmorphic features took place prior to 16 gestational weeks and has been described elsewhere as a possible consequence of interrupted neurogenesis with severe brain injury [1].

Although some authors did not observe changes in umbilical and cerebral blood flow (even in the most severe cases) [7, 12, 20], Doppler flow studies can be used in the evaluation of these major arterial branches [7, 13], even when possible

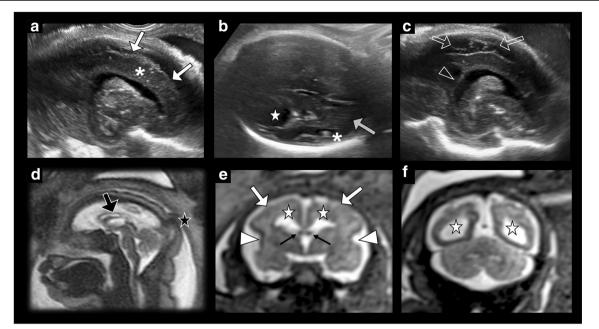

Fig. 1 Prenatal **a**-**c** ultrasonography and **d**-**f** magnetic resonance in confirmed fetal Zika virus infections. **a**, **b**, **e** Simplified gyral pattern with agyria and pachygyria (solid arrow). **a**, **b** Subcortical calcifications (white asterisk). **d** Microcephaly with prominent occiput (black star) and hypoplastic corpus callosum (black arrow). **e** Thickened fornices (black

FBDS is suspected. Besides, the findings of normal umbilical and uterine artery Doppler ultrasounds suggest that fetal growth restriction is related to fetal infection [20].

Microcephaly is a nonspecific finding and the differential diagnosis includes a wide range of other conditions such as the

thin arrows). **b**, **e**, **f** Ventriculomegaly with **f** occipital horns dilated out of proportion to the **e** frontal horns due to parieto-occipital gray and white matter loss (white star), and **c** intraventricular septation adjacent the atrium (open arrowhead). **c** Enlarged extra-axial subarachnoid space (open arrow)

classic TORCH infections, human immunodeficiency and chikungunya viruses, teratogens (such as radiation, antiepileptic drugs, alcohol, cocaine, antiepileptic drugs, lead, or mercury intoxication), maternal malnutrition, and genetic disorders [20, 25, 27, 31, 36]. In addition, although microcephaly is

Fig. 2 Postnatal computed tomography (CT) with multiplanar reformations with **a–c** 3D reconstructions of an infant with congenital Zika infection. **a– d** Cranial vault partial collapse with overlapped sutures (arrows), prominent occiput (arrowhead), and scalp rugae (asterisk)

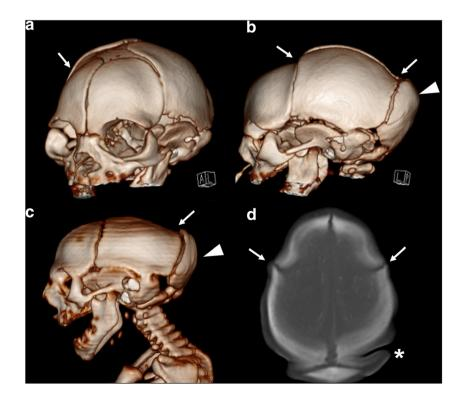

considered the most common reported sign of CZS, ZIKVpositive newborns with normal head size but severe brain development disruption and brain tissue destruction have been described [1, 13, 17]. Those less common presentations were usually also associated with brain stem calcification and marked hydrocephalus [13, 17].

# Cortical development abnormalities and defective neuronal migration

Cortical development abnormalities (CDA) are believed to be related to the death of cortical progenitor cells caused by the virus [25], being best evaluated by MR imaging. CDA associated with CSZ findings are usually asymmetrical and include more frequently irregular areas of sulci and/or gyri, and focal cortical malformation, agyria, and polymicrogyria or pachygyria [7, 13, 20, 26, 28, 29] (Fig. 3). Most infected neonates presented shallow sulci and wide interhemispheric and Sylvian fissures as well as anomalous myelination [13, 28]. Simplified gyral pattern refers to few gyri and shallow sulci, being related to abnormal neuronal and glial proliferation, with deficits in cell production and/or white matter development. Polymicrogyria and pachygyria are predominantly

Fig. 3 a, c Prenatal magnetic resonance and postnatal b computed tomography (CT) and d MR of congenital Zika infection cases. a, c Microcephaly and reduced brain volume, craniofacial disproportion with decreased vertical size of the skull, and prominent occipital bone (thick arrow). a Enlarged torcula filled with heterogeneous material probably related to thrombus presence (white asterisk). a, c Hypoplastic corpus callosum (thin arrow) and c brain stem (gray long arrow). b, d Shallow sulci and Sylvian fissure with hypodeveloped opercula and insular cortex (solid arrowhead). b, d Corticosubcortical hypointensity with thickened blurred borders (curved arrow). d Ventriculomegaly with dilated occipital horns (black asterisk) and intraventricular septations (black arrowhead). b

Brain calcifications as hyperdense foci on CT scan (black star)

found in the frontal lobes, while a simplified gyral pattern is more found in the parieto-occipital lobes, or diffusely [25, 28]. Pachygyria happens early in pregnancy, between the 12th and 16th gestational weeks [25], and is related to abnormal neuronal migration [25, 28]. Herein, areas of flat, broad, and thickened gyri are observed [25]. Abnormalities in cortical migration and heterotopias [1, 17, 38], cerebellar cortical dysplasia [17], and meningeal glioneuronal heterotopia [17, 38] were also reported.

Interruption in late stages of neuronal migration and cortical organization can lead to polymicrogyria originating only after the 20th gestational week [37]. Due to the presence of numerous microgyri and microsulci, the cortex is thickened, and the cortical and subcortical surface junctions are irregular [23, 25, 39].

# Parenchymal calcifications

Fetal or newborn brain calcification detection is a strong hallmark of congenital infection (Fig. 4), which is usually the first diagnostic hypothesis when identified. CT remains the best imaging method for its identification and delineation as it appears as a hyperdense focus [25]. Brain calcification can

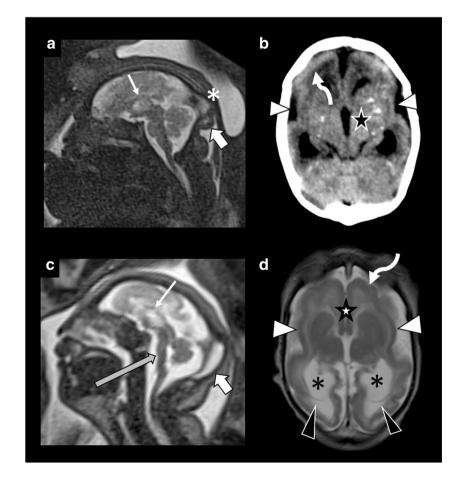

Fig. 4 Numerous parenchymal calcifications (arrowheads) due to congenital Zika infections on **a–c** computed tomography, **d** gestational ultrasound, and **e** T1-weighted magnetic resonance. Other findings: ventriculomegaly (white asterisk), prominent occiput (star), scalp rugae (thin arrows), and enlarged extra-axial subarachnoid spaces (curved arrow)

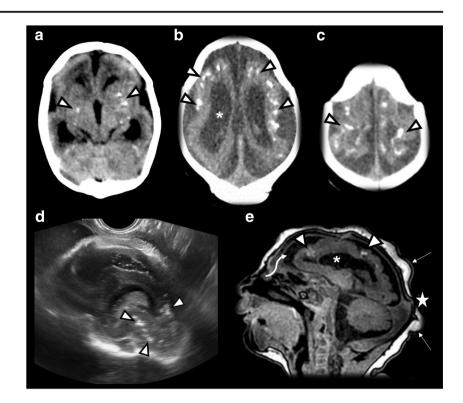

also be depicted postnatally by transfontanellar ultrasonography (US) as hyperechoic foci [20, 24, 25].

Oliveira-Szjenfeld et al. considered brain calcifications as an inclusion criterion for the presumed ZIKV infection and served as well to rule out microcephaly due to causes other than infection such as other congenital syndromes or unrecognized prematurity [13]. Calcifications in CZS infection could affect cortical regions, gray-white matter junction, basal ganglia and/or thalamus, brain stem, cerebellum, or periventricular regions [4, 13, 20, 26, 30]. When present, periventricular calcifications were related to areas of severe parenchymal thinning [13, 20]. In some cases, a layered calcification appearance was seen with cortical, gray, and white matter [13].

A candelabra-like pattern of basal ganglia calcification was described by Schaub et al. in two cases of an US follow-up study of ZIKV-infected fetuses, suggesting lenticulostriate vasculopathy. This pattern is nonspecific and can also be observed in congenital cytomegalovirus infection [20].

In another study, postnatal CT scans detected intracranial calcifications preferentially in the cerebral hemispheres, mainly involving the frontal and parietal lobes. Calcifications were also detected in the basal ganglia and in the thalamus [25, 29, 40], and less frequently in the brain stem and cerebellum [25]. Calcification's morphology was varied: punctiform, in band, coarse, or even isolated calcium spots [25].

The best MR sequences to demonstrate intracranial calcifications were reported to be the susceptibility magnetic weighted (SWi) and T2\* gradient echo sequences, where calcifications appear as dark hypointense foci. Differential diagnoses for such signal presentation on those sequences are iron deposition and hemosiderin/ferritin. Calcifications may show hyperintense signal on T1-weighted MR images, with possible differential diagnoses being melanin, methemoglobin, manganese deposition, or lipid [25].

Intraparenchymal calcifications tend to be more severe in CZS than in other TORCH infections [13] and frequently are observed in the gray-white matter junction [7, 13, 40]. On one hand, cytomegalovirus intracranial calcifications are frequent-ly periventricular [25, 31], although asymmetric basal ganglia, cortical, and white matter calcifications may also be observed [25]. Congenital toxoplasmosis has hydrocephalus and periventricular, thalamic, basal ganglia, and cortical calcifications (present in 50–80% of cases) as main changes [25].

Calcifications may represent "scars" secondary to brain cell destruction, with calcium deposition over time [13, 25, 31].

#### Subependymal cysts

The subependymal area is closely related to the lateral ventricle boundaries and the germinal matrix, where neuronal precursor cells are initially located. Subependymal pseudocysts can be observed in this region and are commonly depicted before and after birth, mostly carrying a favorable prognosis. Nevertheless, they can be related to infectious intrauterine diseases such as that by cytomegalovirus and CZS, especially when isolated and in the occipital localization [23].

Another common feature in confirmed or presumed CZS infection is abnormalities in the corpus callosum [7, 13, 20, 23, 28] (Figs. 1 and 3) which are easily detected on US and MR imaging. This finding is more difficult to be recognized on CT scans, but should be considered when pronounced colpocephaly without visualization of the body of the corpus callosum is detected [13]. Melo et al. [7] suggest that changes in the corpus callosum may be related to decreased number of neuronal cells and/or the interference in the neuronal migration process by the ZIKV itself. Schaub et al. [20] reported progressive and severe corpus callosum hypoplasia with normal pericallosal artery in all Doppler scans obtained in a sequential ultrasound assessment follow-up study, probably due to insufficient development of fibers that cross the midline. They observed normal corpus callosum embryological formation without vascular compromise.

#### Ventriculomegaly

Although many cases of CZS are associated with microcephaly, sometimes a normal head circumference is observed during pregnancy or after birth, even when extensive brain compromise is detected. This could be due to severe ventriculomegaly [4, 7, 13, 17] which masks a small microcephalic brain [25, 28], presumably related to obstructed ventricles [10]. As a consequence, isolated fetal head circumference measurement may not be a good prognosis predictor in congenital ZIKV infection [20]. Ventriculomegaly could range from mild to severe [7–9, 12, 13, 17, 23, 28]. The occipital horns of the lateral ventricles are often dilated out of proportion to the frontal horns due to parieto-occipital volume loss [13, 25] (Fig. 1). Some infants present with reduced cerebrospinal fluid (CSF) absorption or obstruction of its pathways leading to hydrocephalus and usually with severe brain stem calcification [13, 25]. Intraventricular septations typically occur in occipital horns and may also be observed pre- and/or postnatally [13, 18] (Figs. 1 and 3).

#### Enlarged extra-axial subarachnoid space

Although these findings can be considered normal variations, they were reported to be more frequent in CZS, especially in the most severe cases [20, 28], probably due to brain atrophy or cortical underdevelopment [13, 23, 28] (Figs. 1 and 4). Prominent extra-axial spaces were frequently observed despite ventriculomegaly [4, 13, 23, 28, 30].

#### Infratentorial brain anomalies

# Brainstem and cerebellar abnormalities

Posterior fossa changes included brain stem abnormalities such as thin and atrophic pons (Fig. 3) or a kink at the pontomedullary junction, thinned spinal cord, enlarged cisterna magna [7, 13, 20, 23, 28], and hypoplastic cerebellar vermis and/or hemispheres [7, 8, 13, 16, 20, 28, 29].

Melo et al. describe fetal deaths shortly after birth due to respiratory failure in severely affected infants with slender brain stem. Indeed, fetal MR imaging may play an important role on the evaluation of newborn survival based on brain stem abnormalities [7].

Calcifications and hypoplasia were noticed in the brain stem, mainly in the pons, and in the cerebellum of infants with CZS [28], possibly secondary to Wallerian degeneration and/ or development arresting of pontocerebellar connections and the corticobulbar and corticospinal tracts [25, 38].

Dysmorphic brain stem associated with aqueduct stenosis is a more severe manifestation of infection and can lead to secondary supratentorial hydrocephaly [4, 13, 17].

#### Spinal cord and congenital contractures

Multiple congenital joint contractures (arthrogryposis) can be even detected with US during pregnancy [7, 13, 26, 31]. The early development of arthrogryposis can be a consequence of degeneration of motor neurons of long descending tracts (including corticospinal tracts) in the brain stem and spinal cord [12, 17, 41], interfering with neuromuscular signaling and leading to reduced fetal movements or akinesia [8, 25, 31, 41] and fixed postures and deformities [25, 31] (Fig. 5).

Spine MRI of patients with ZIKV infection and arthrogryposis shows apparent thinning of the spinal cord and specifically reduced ventral roots of the medullary cone [25].

Aragão et al. observed that most babies with CZS presented some degree of spinal cord thickness reduction. This reduction was predominant in the thoracic segment in cases without arthrogryposis and compromised the whole spinal cord in cases of arthrogryposis [25, 42].

It is important to note that congenital arthrogryposis has also been associated with other intrauterine infections such as rubella, varicella, and Coxsackie B [31].

### **Ocular findings**

Although posterior segment compromise (retina and optic nerve) is the most prevalent in ZIKV infection [25, 26, 33, 42], asymmetrical microphthalmia [1, 17, 31], cataracts, herniation of the orbital fat into the cranial vault [13, 17, 18, 43], glaucoma [1], intraocular calcifications, iris coloboma [25, 26, 33], and lens subluxation were also described [25, 33].

Fig. 5 Different cases of congenital Zika arthrogryposis. Multiple joint and limb congenital contractures are observed involving superior and inferior limbs, with limitations of passive and active range of motion. a, b Gestational 3D ultrasonography and **f**, **g** computed tomography (CT) images including 3D CT f bone and g surface reconstructions. Contractures of a, c, d, i digits and b, d, i abnormal feet anatomy (talipes equinovarus) are easily recognized with f hip deformity

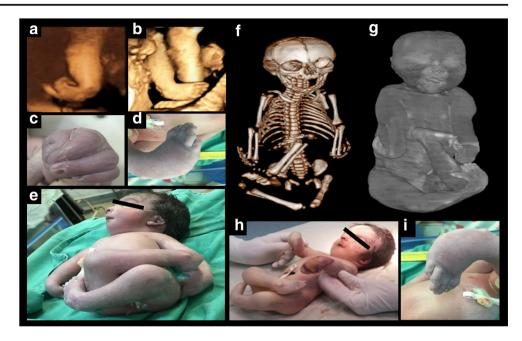

The main risk factors associated with ocular findings are the gestational trimester when the infection occurred and the severity of microcephaly at birth. Babies exposed to ZIKV in the first trimester of pregnancy or those born with severe microcephaly have a greater chance of ocular abnormalities at birth [25, 33, 43].

# Conclusions

Zika was declared an international public health emergency concern by the World Health Organization (WHO) in 2016 [28, 44], as it became the first new major infectious disease linked to human birth defects discovered in more than half a century [34]. In most cases, maternal ZIKV infection is often mild or not detected. Nevertheless, exposure to ZIKV during pregnancy can lead to devastating effects on the developing fetus [25]. Although most CZS infections may be related to severe fetal central nervous system compromise, pregnancies are considered low risk where a high prevalence of vaginal (78%) and term (91%) deliveries are reported [26].

Ultrasonography (gestational or transfontanellar) must be the first imaging method in the evaluation of CZS. Nevertheless, the fontanelles are usually small or even closed at birth due to microcephaly, which can hinder examination [20, 26, 30, 31]. Although more expensive than US, and despite the use of ionizing radiation, CT is a faster imaging technique, with high sensibility to detect calcifications and capable to check other CNS malformations. Fetal and/or postnatal MR and CT are complementary tools to gestational, fetal, and neonatal US findings [7, 23]. CT is widely available and less expensive than MR. On the other hand, MR radiation free is the best choice for detailed evaluation of CNS components (brain and spinal cord), also allowing clear demonstration of brain calcifications [25]. However, it is a timeconsuming examination that usually requires sedation.

Acknowledgements We gratefully acknowledge the members of the Brazilian Network BRAZIKA (Rede Internacional de Estudos Sobre Zika no Brasil).

**Financial support** This work was funded by different grants from the Brazilian Council for Development of Science and Technology (CNPq, Ref: 440909/2016-3), the CAPES Foundation, the Brazilian Ministry of Education (Ref. 88887.116625/2016-01), the Rio de Janeiro Foundation for the Support of Science (FAPERJ, Ref: E-26/201.319/2016), and intramural grants from the D'Or Institute for Research and Education (IDOR, PNeuro).

Author contributions A.S.S. and F.T.M. wrote and edited the initial drafts. All authors reviewed the final draft.

#### Compliance with ethical standards

Conflict of interest All authors reported no conflicts of interest.

#### References

- Carvalho NS, Carvalho BF, Dóris B, Biscaia ES, Fugaça CA, Noronha L (2017) Zika virus and pregnancy: an overview. Am J Reprod Immunol 77(2):e12616. https://doi.org/10.1111/aji.12616.
- Garcez PP, Loiola EC, Costa RM, Higa LM, Trindade P, Delvecchio R, Nascimento JM, Brindeiro R, Tanuri A, Rehen SK (2016) Zika virus impairs growth in human neurospheres and brain organoids. Science 352(6287):816–818
- Garcez PP, Nascimento JM, de Vasconcellos JM, Madeiro da Costa R, Delvecchio R, Trindade P, Loiola EC, Higa LM, Cassoli JS, Vitória G, Sequeira PC, Sochacki J, Aguiar RS, Fuzii HT, de Filippis AM, da Silva Gonçalves Vianez JL Jr, Tanuri A, Martinsde-Souza D, Rehen SK (2017) Zika virus disrupts molecular

fingerprinting of human neurospheres. Sci Rep; published online. https://doi.org/10.1038/srep40780

- Mehrjardi MZ, Keshavarz E, Poretti A, Hazin AH (2016) Neuroimaging findings of Zika virus infection. A review article. Jpn J Radiol 34(12):765–770
- Li H, Saucedo-Cuevas L, Shresta S, Gleeson JG (2016) The neurobiology of Zika virus. Neuron 92(5):949–958
- 6. Driggers RW, Ho CY, Korkonen EM, Kuivanen S, Jääskeläinen AJ, Smura T, Rosenberg A, Hill AH, DeBiasi RL, Vezina G, Timofeev J, Rodriguez FJ, Levanov L, Razak J, Iyengar P, Hennenfent A, Kennedy R, Lanciotti R, du Plessis A, Vapalahti O (2016) Zika virus infection with prolonged maternal viremia and fetal brain abnormalities. N Engl J Med 374(22):2142–2151
- Melo ASO, Aguiar RS, Amorim MMR, Arruda MB, Melo FO, Ribeiro STC, Batista AGM, Ferreira T, Santos MPS, Sampaio VV, Moura SEM, Rabello LP, Gonzaga CE, Malinger G, Ximenes R, Oliveira-Szejnfeld OS, Tovar-Moll F, Chimelli L, Silveira PP, Delvechio R, Higa L, Campanati L, Nogueira RMR, Filippis AMB, Szejnfeld J, Voloch CM, Ferreira OC Jr, Brindeiro RM, Tanuri A (2016) Congenital Zika virus infection: beyond neonatal microcephaly. JAMA Neurol 73(12):1407–1416
- Martines RB, Bhatnagar J, Ramos AMO, Davi HPF, Iglezias DAS, Kanamura CT, Keating MK, Hale G, Silva-Flannery L, Muehlenbachs A, Ritter J, Gary J, Rollin D, Goldsmith CS, Reagan-Steiner S, Ermias Y, Suzuki T, Luz KG, Oliveira WK, Lanciotti R, Lambert A, Shieh WJ, Zaki SR (2016) Pathology of congenital Zika syndrome in Brazil: a case series. Lancet 388(10047):898–904
- França GV, Schuler-Faccini L, Oliveira WK, Henriques CM, Carmo EH, Pedi VD, Nunes ML, Castro MC, Serruya S, Silveira MF, Barros FC, Victoria CG (2016) Congenital Zika virus syndrome in Brazil: a case series of the first 1501 livebirths with complete investigation. Lancet 388(10047):891–897
- Martines RB, Bhatnagar J, Keating MK, Silva-Flannery L, Muehlenbachs A, Gary J, Goldsmith C, Hale G, Ritter J, Rollin D, Shieh WJ, Luz KG, Ramos AMO, Davi HPF, Oliveira WK, Lanciotti R, Lambert A, Zaki S (2016) Notes from the field: evidence of Zika virus infection in brain and placental tissues from two congenitally infected newborns and two fetal losses—Brazil, 2015. MMWR Morb MortalWkly Rep 65(6):159–160
- Shastry S, Koenig KL, Hirshon JM (2016) Zika virus: critical information for emergency providers. Emerg Med Clin North Am 34(3):e25–e37
- Mlakar J, Korva M, Tul N, Popović M, Poljšak-Prijatelj M, Mraz J, Kolenc M, Rus KR, Vipotnik TV, Vodušek VF, Vizjak A, Pižem J, Petrovec M, Županc TA (2016) Zika virus associated with microcephaly. N Engl J Med 374(10):951–958
- 13. Oliveira-Szejnfeld OS, Levine D, Melo ASO, Amorim MMR, Batista AG, Chimelli L, Tanuri A, Aguiar RS, Malinger G, Ximenes R, Robertson R, Szejnfeld J, Tovar-Moll F (2016) Congenital brain abnormalities and Zika virus: what the radiologist can expect to see prenatally and postnatally. Radiology 281(1):203–218
- 14. Calvet G, Aguiar RS, Melo ASO, Sampaio SA, de Filippis I, Fabri A, Araujo ESM, de Sequeira PC, de Mendonça MCL, de Oliveira L, Tschoeke DA, Schrago CG, Thompson FL, Brasil P, Dos Santos FB, Nogueira RMR, Tanuri A, de Filippis AMB (2016) Detection and sequencing of Zika virus from amniotic fluid of fetuses with microcephaly in Brazil: a case study. Lancet Infect Dis 16(6):653–660
- Schwatz DA (2017) Viral infection, proliferation, and hyperplasia of Hofbauer cells and absence of inflammation characterize the placental pathology of fetuses with congenital Zika virus infection. Arch Gynecol Obstet 295:1361–1368
- Sarno M, Sacramento GA, Khouri R, Rosário MS, Costa F, Archanjo G, Santos LA, Nery N Jr, Vasilakis N, Ko AI, Almeida ARP (2016) Zika virus infection and stillbirths: a case of hydrops

fetalis, hydranencephaly and fetal demise. PLoS Negl Trop Dis 10(2):e0004517

- 17. Chimelli L, Melo ASO, Avvad-Portari E, Wiley CA, Camacho AHS, Lopes VS, Machado HN, Andrade CV, Dock DCA, Moreira ME, Tovar-Moll F, Oliveira-Szejnfeld OS, Carvalho ACG, Ugarte ON, Batista AGM, Amorim MMR, Melo FO, Ferreira TA, Marinho JRL, Azevedo GS, Leal JIBF, Costa RFM, Rehen S, Arruda MB, Brindeiro RM, Delvechio R, Aguiar RS, Tanuri A (2017) The spectrum of neuropathological changes associated with congenital Zika virus infection. Acta Neuropathol 133(6):983–999
- Eppes C, Rac M, Dunn J, Versalovic J, Murray KO, Suter MA, Sanz Cortes M, Espinoza J, Seferovic MD, Lee W, Hotez P, Mastrobattista J, Clark SL, Belfort MA, Aagaard KM (2017) Testing for Zika virus infection in pregnancy: key concepts to deal with an emerging epidemic. Am J Obstet Gynecol 216(3):209–225
- Zacharias N, Whitty J, Noblin S, Tsakiri S, Garcia J, Covinsky M, Bhattacharjee M, Saulino D, Tatevian N, Blackwell S (2017) First neonatal demise with travel-associated Zika virus infection in the United States of America. AJP Rep 7(2):e68–e73
- 20. Schaub B, Gueneret M, Jolivet E, Decatrelle V, Yazza S, Gueye H, Monthieux A, Juve ML, Gautier M, Najioullah F, Vouga M, Voluménie JL, Baud D (2017) Ultrasound imaging for identification of cerebral damage in congenital Zika virus syndrome: a case series. Lancet Child Adolesc Health 1:45–55
- Cordeiro MT, Pena LJ, Brito CA, Gil LH, Marques ET (2016) Positive IgM for Zika virus in the cerebrospinal fluid of 30 neonates with microcephaly in Brazil. Lancet 387(10030):1811–1812
- Johansson MA, Mier-y-Teran-Romero I, Reefhuis J, Gilboa SM, Hills SI (2016) Zika and the risk of microcephaly. N Engl J Med 375(1):1–4
- Guillemette-Artur P, Besnard M, Eyrolle-Guignot D, Jouannic JM, Garel C (2016) Prenatal brain MRI of fetuses with Zika virus infection. Pediatr Radiol 46(7):1032–1039
- 24. Bhat V, Bhat V (2014) Neonatal neurosonography: a pictorial essay. Indian J Radiol Imaging 24(4):389–400
- Aragão MFVV (2017) Zika in focus. Postnatal Clinical, Laboratorial and Radiological Aspects. Springer International Publishing AG. https://doi.org/10.1007/978-3-319-53643-9.
- Meneses JDA, Ishigami AC, de Mello LM, de Albuquerque LL, de Brito CAA, Cordeiro MT, Pena LJ (2017) Lessons learned at the epicenter of Brazil's congenital Zika epidemic: evidence from 87 confirmed cases. Clin Infect Dis 64(10):1302–1308
- 27. Schuler-Faccini L, Ribeiro EM, Feitosa IML, Horovitz DDG, Cavalcanti DP, Pessoa A, Doriqui MJR, Neri JI, Neto JMP, Wanderly HYC, Cernach M, El-Husny AS, Pone MVS, Serao CLC, Sanseverino MTV, Brazilian Medical Genetics Society-Zika Embriopathy Task Force (2016) Possible association between Zika virus infection and microcephaly—Brazil, 2015. MMWR Morb Mortal Wkly Rep 65(3):59–62
- de Fatima Vasco Aragão M, van der Linden V, Brainer-Lima AM, Coeli RR, Rocha MA, Silva OS, Carvalho MDCG, van der Linden A, Holanda AC, Valenca MM (2016) Clinical features and neuroimaging (CT and MRI) findings in presumed Zika virus related congenital infection and microcephaly: retrospective case series study. BMJ 353:i1901
- Hazin NA, Poretti A, Martelli CMT, Huisman TA, Microcephaly Epidemic Research Group (2016) Computed tomographic findings in microcephaly associated with Zika virus. N Engl J Med 374(22): 2193–2195
- 30. Del Campo M, Feitosa IML, Ribeiro EM, Horovitz DDG, Pessoa ALS, França GVA, García-Alix A, Doriqui MJR, Wanderley HYC, Sanseverino MVT, Neri JICF, Pina-Neto JM, Santos ES, Verçosa I, Cernach MCSP, Medeiros PFV, Kerbage SC, Silva AA, van der Linden V, Martelli CMT, Cordeiro MT, Dhalia R, Vianne FSL, Victora CG, Cavalcanti DP, Shuler-Faccini L, Zika Embriopathy

Task Force-Brazilian Society of Medical Genetics ZEFT-SBGM (2017) The phenotypic spectrum of congenital Zika syndrome. Am J Med Genet A 173(4):841–857

- Moore CA, Staples JE, Dobyns WB, Pessoa A, Ventura CA, Fonseca EB, Ribeiro EM, Ventura LO, Neto NN, Arena JF, Rasmussen SA (2017) Characterizing the pattern of anomalies in congenital Zika syndrome for pediatric clinicians. JAMA Pediatr 171(3):288–295
- Leyser M, Nascimento OJM (2017) Congenital Zika virus infection: beyond neonatal microcephaly. JAMA Neurology 74(5):610
- Ticconi C, Pietropolli A, Rezza G (2016) Zika virus infection and pregnancy: what we do and do not know. Pathog Glob Health 110(7–8):262–268
- Petersen LR, Jamieson DJ, Powers AM, Honein MA (2016) Zika virus. N Engl J Med 374(16):1552–1563
- Corona-Rivera JR, Corona-Rivera E, Romero-Velarde E, Hernández-Rocha J, Bobadilla-Morales L, Corona-Rivera A (2001) Report and review of the fetal brain disruption sequence. Eur J Pediatr 160(11):664–667
- Schwartz DA (2017) The origins and emergence of Zika virus, the newest TORCH infection. What's old is new again. Arch Pathol Lab Med 141(1):18–25
- Barkovich AJ, Guerrini R, Kuzniecky RI, Jacson GD, Dobyns WB (2012) A developmental and genetic classification for malformations of cortical development: update 2012. Brain 135(Pt 5):1348–1369
- Štrafela P, Vizjak A, Mraz J, Mlakar J, Pižem J, Tul N, Županc TA, Popović M (2016) Zika virus-associated micrencephaly: a thorough description of neuropathologic findings in the fetal central nervous system. Arch Pathol Lab Med 141(1):73–81

- Barkovich AJ, Hevner R, Guerrini R (1999) Syndromes of bilateral symmetrical polymicrogyria. AJNR Am J Neuroradiol 20(10): 1814–1821
- Carvalho FH (2017) Response to "Associated ultrasonography findings in fetuses with microcephaly because of suspected Zika vírus (ZIKV) infection during pregnancy". Prenat Diagn 37(2): 207–208
- Kowalczyk B, Felus J (2016) Arthrogryposis: an update on clinical aspects, etiology, and treatment strategies. Arch Med Sci 12(1):10–24
- 42. Aragão MFVV, Brainer-Lima AM, Holanda AC, van der Linden V, Vasco Aragão L, Silva Junior MLM, Sarteschi C, Petribu NCL, Valença MM (2017) Spectrum of spinal cord, spinal root, and brain MRI abnormalities in congenital Zika syndrome with and without arthrogryposis. AJNR Am J Neuroradiol 38(5):1045–1053
- 43. Ventura CV, Maia M, Travassos SB, Martins TT, Patriota F, Nunes ME, Agra C, Torres VL, van der Linden V, Ramos RC, Rocha MA, Silva PS, Ventura LO, Belfort R Jr (2016) Risk factors associated with the ophthalmoscopic findings identified in infants with presumed Zika virus congenital infection. JAMA Ophthalmol 134(8): 912–918
- WHO (2016). Zika situation report. Zika and potential complications. Available at: http://www.who.int/emergencies/zika-virus/ situation-report/12-february-2016/en/
- Sarno M, Aquino M, Pimentel K, Cabral R, Costa G, Bastos F, Brites C (2016) Progressive lesions of central nervous system in microcephalic fetuses with suspected congenital Zika virus syndrome. Ultrasound Obstet Gynecol; published online. https://doi. org/10.1002/uog.17303